

A close-up photograph of a dense carpet of small, star-shaped flowers. The majority of the flowers are bright yellow, but there is a central cluster of white flowers. The plants have small, succulent-like leaves. A bright yellow banner is overlaid on the upper right portion of the image, containing the date in blue, italicized text.

14th November, 2002

A large steel truss bridge spans across a body of water under a sunset sky. The bridge's complex lattice of steel beams is silhouetted against the bright, low sun, which creates a strong lens flare effect. The water in the foreground is dark with some shimmering reflections. In the distance, another bridge and some industrial structures are visible on the horizon.

The mediastinum

The mediastinum

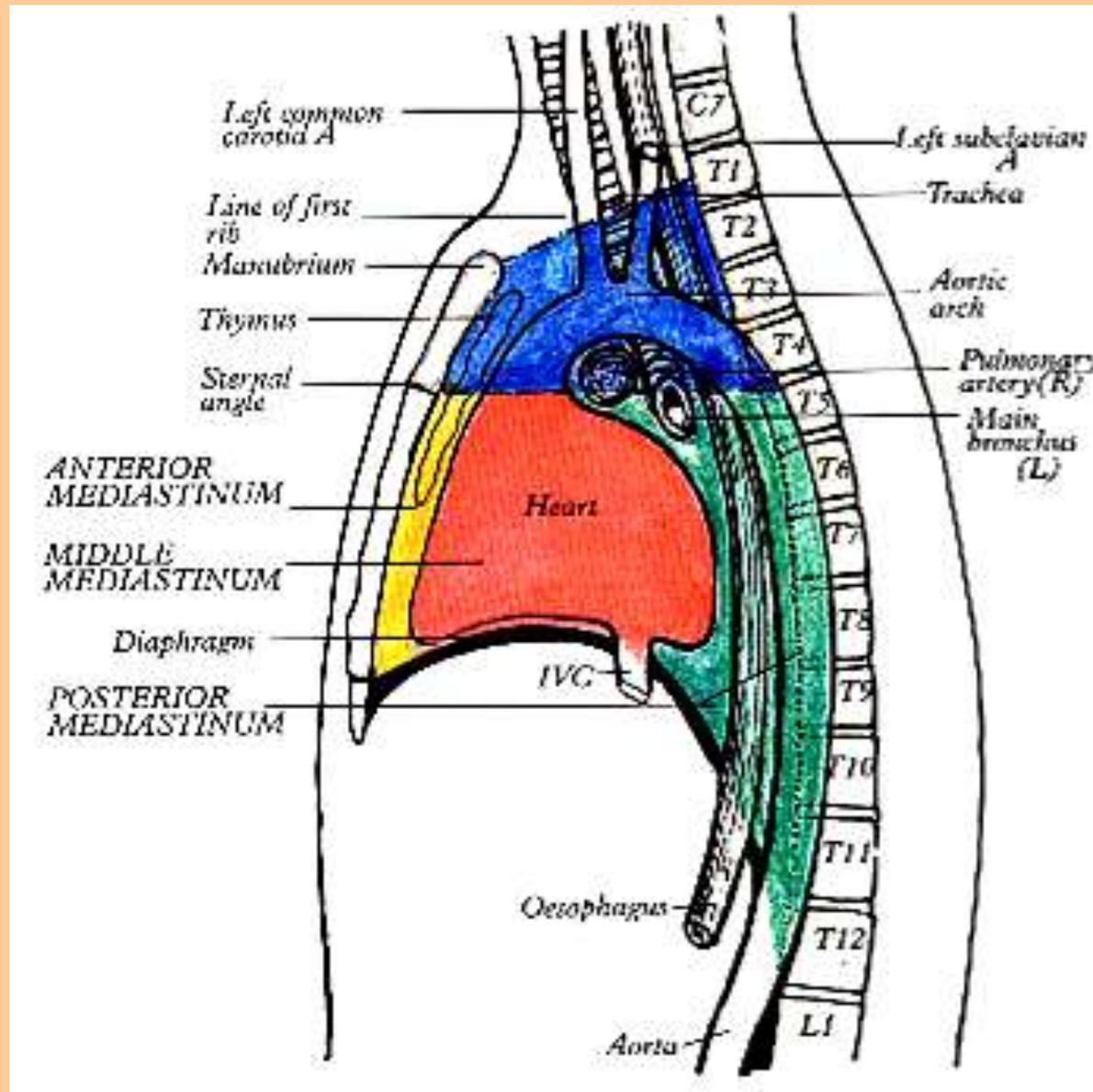

Superior mediastinum, viewed from anterior aspect

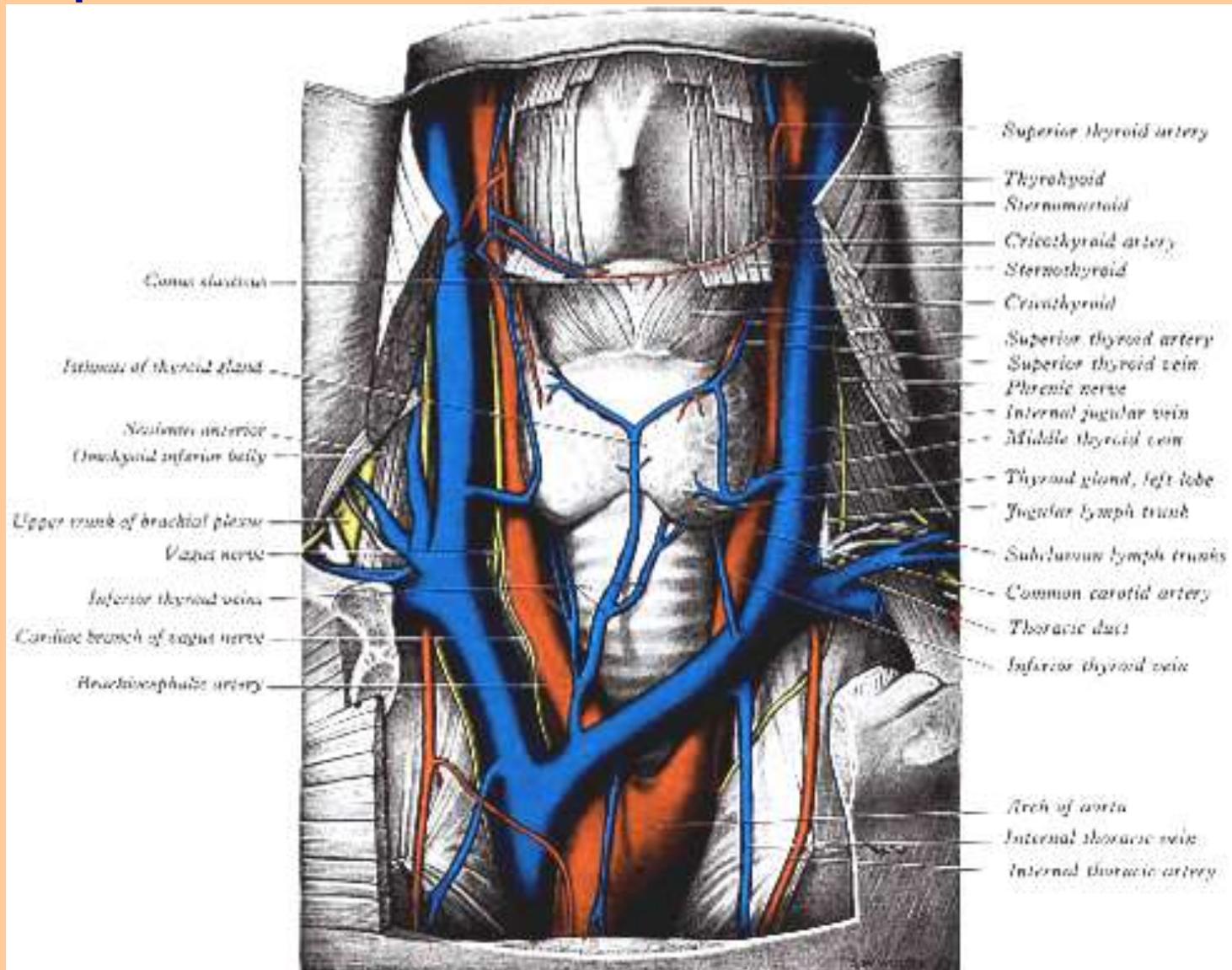

Lateral aspect of mediastinum visualized from right side

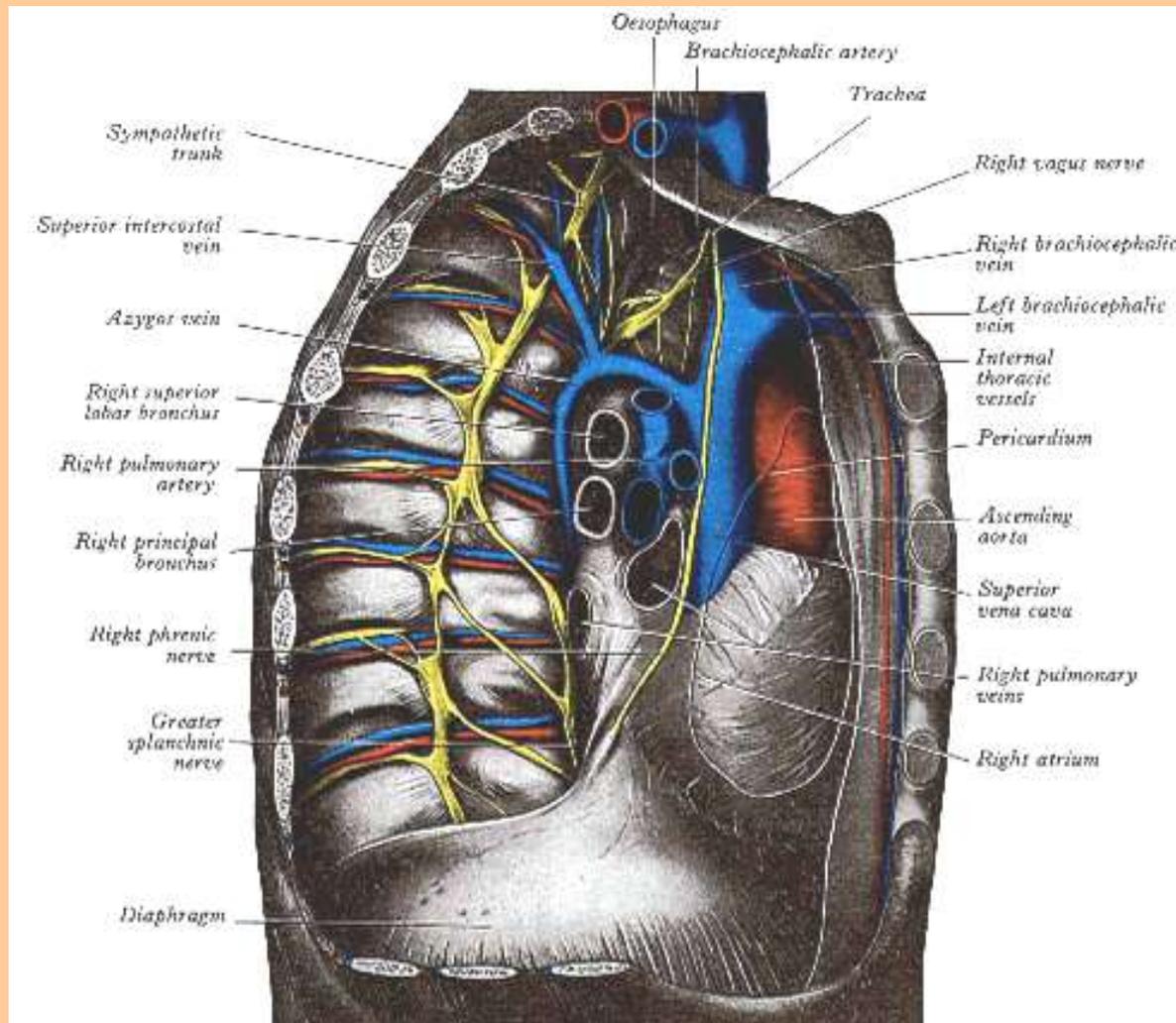

Lateral aspect of mediastinum visualized from left side

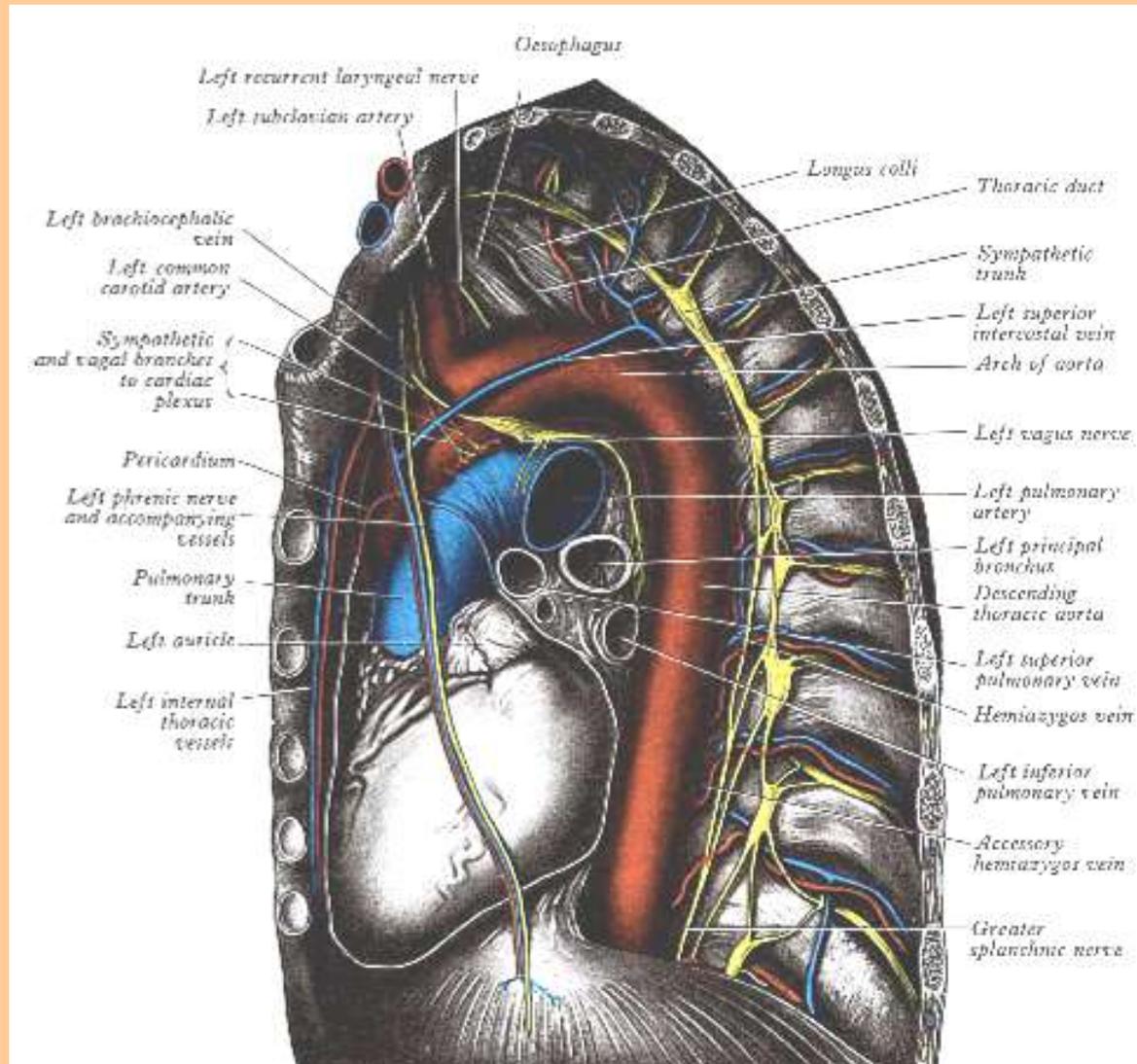

Bifurcation of trachea

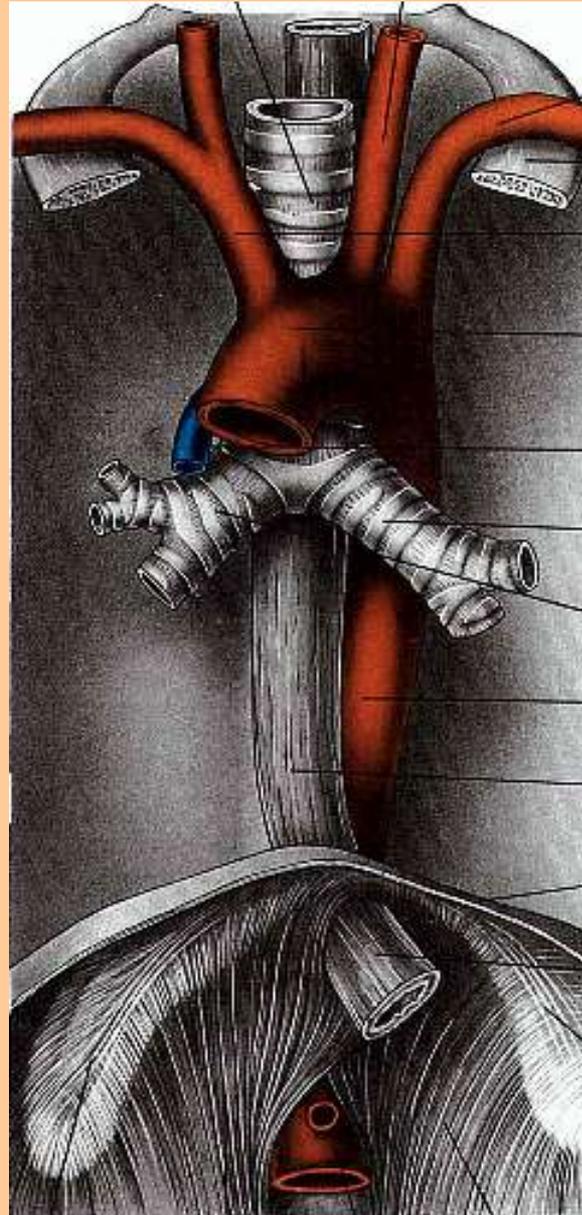

3D reconstruction of mediastinum

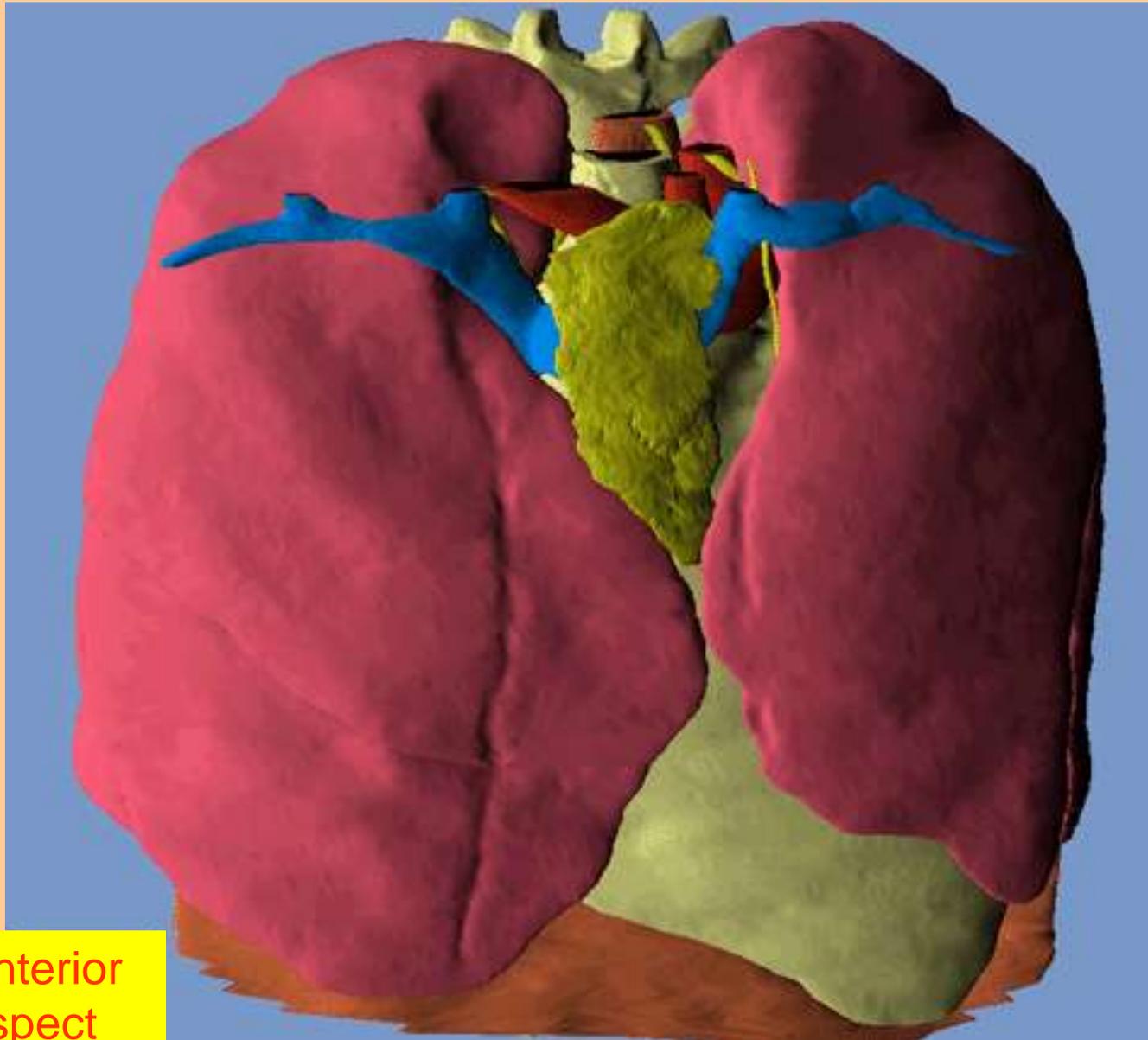

Anterior
aspect

Mediastinum after removing lungs

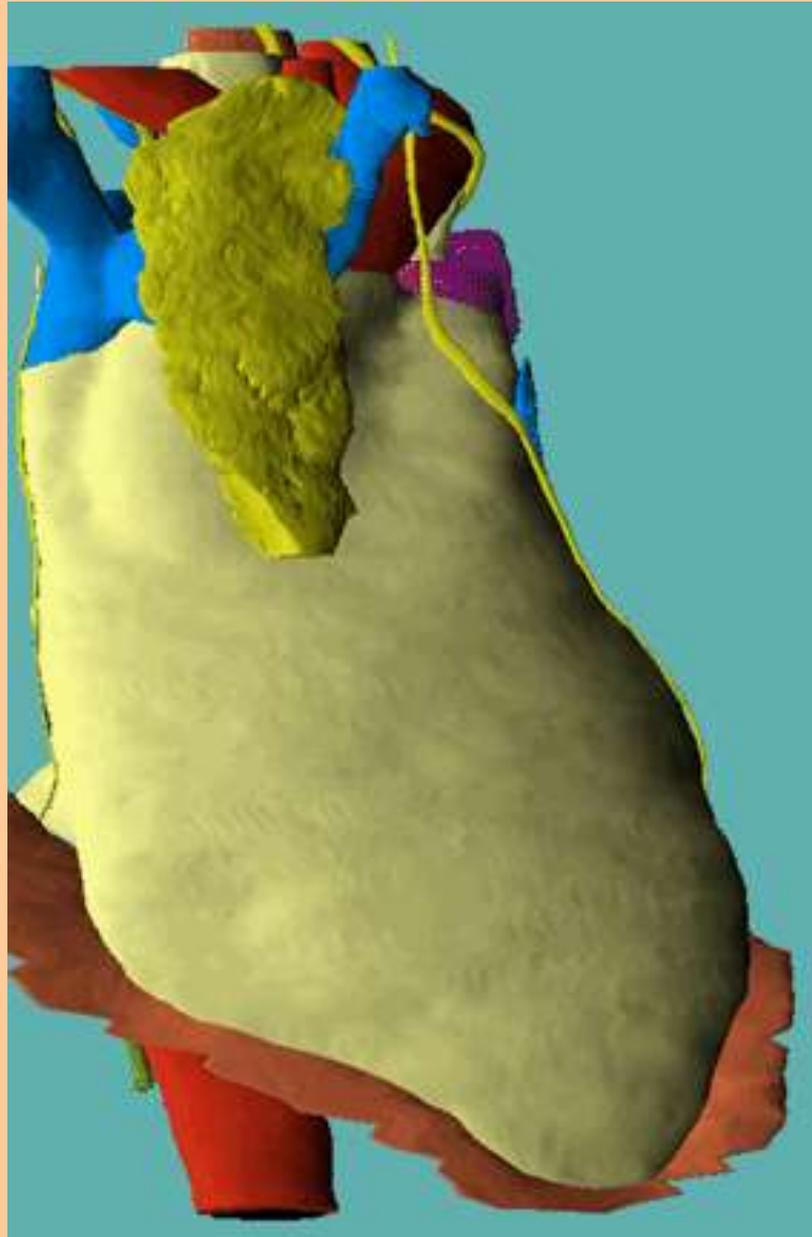

Mediastinum viewed from thoracic inlet

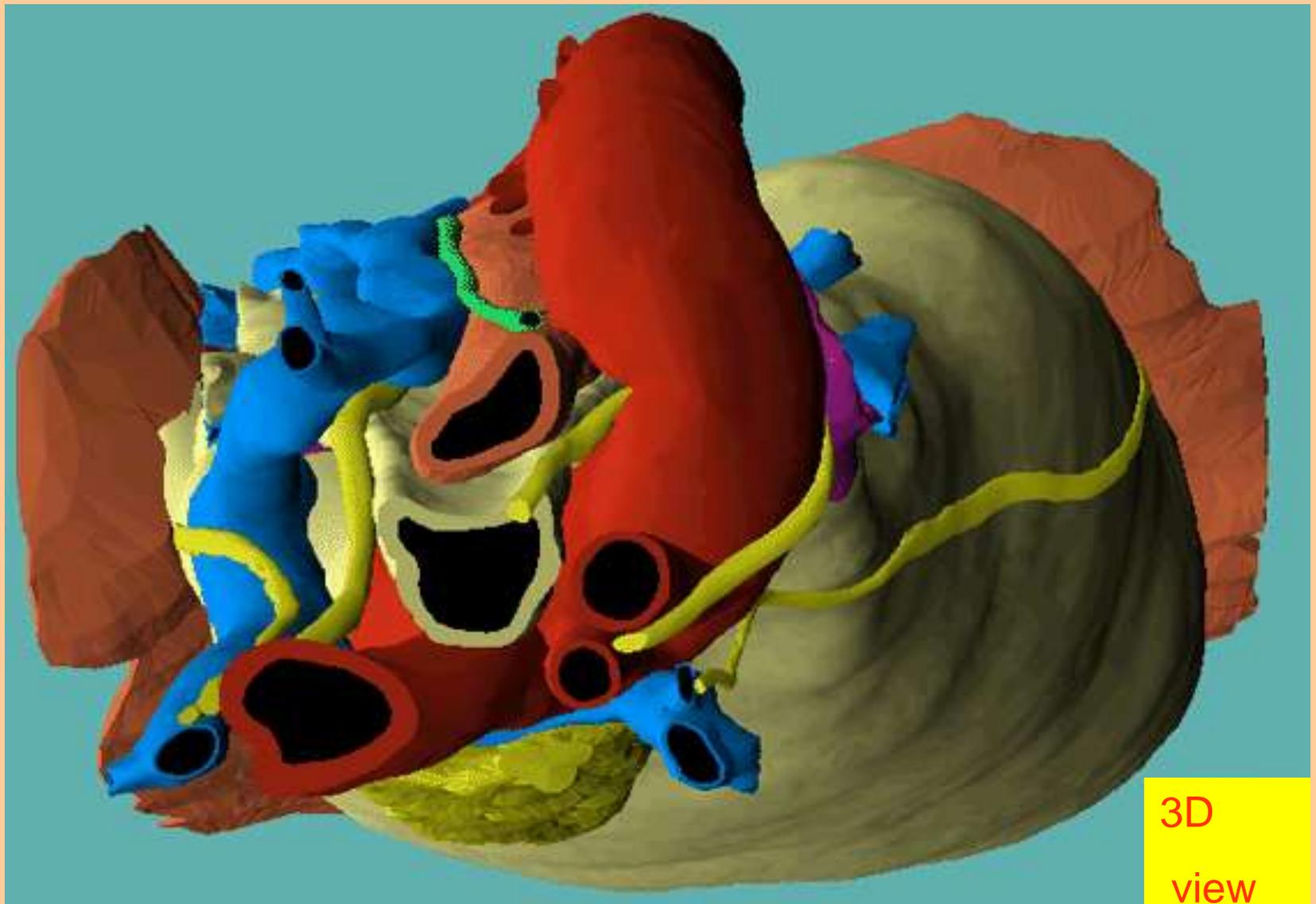

Superior mediastinum from right side

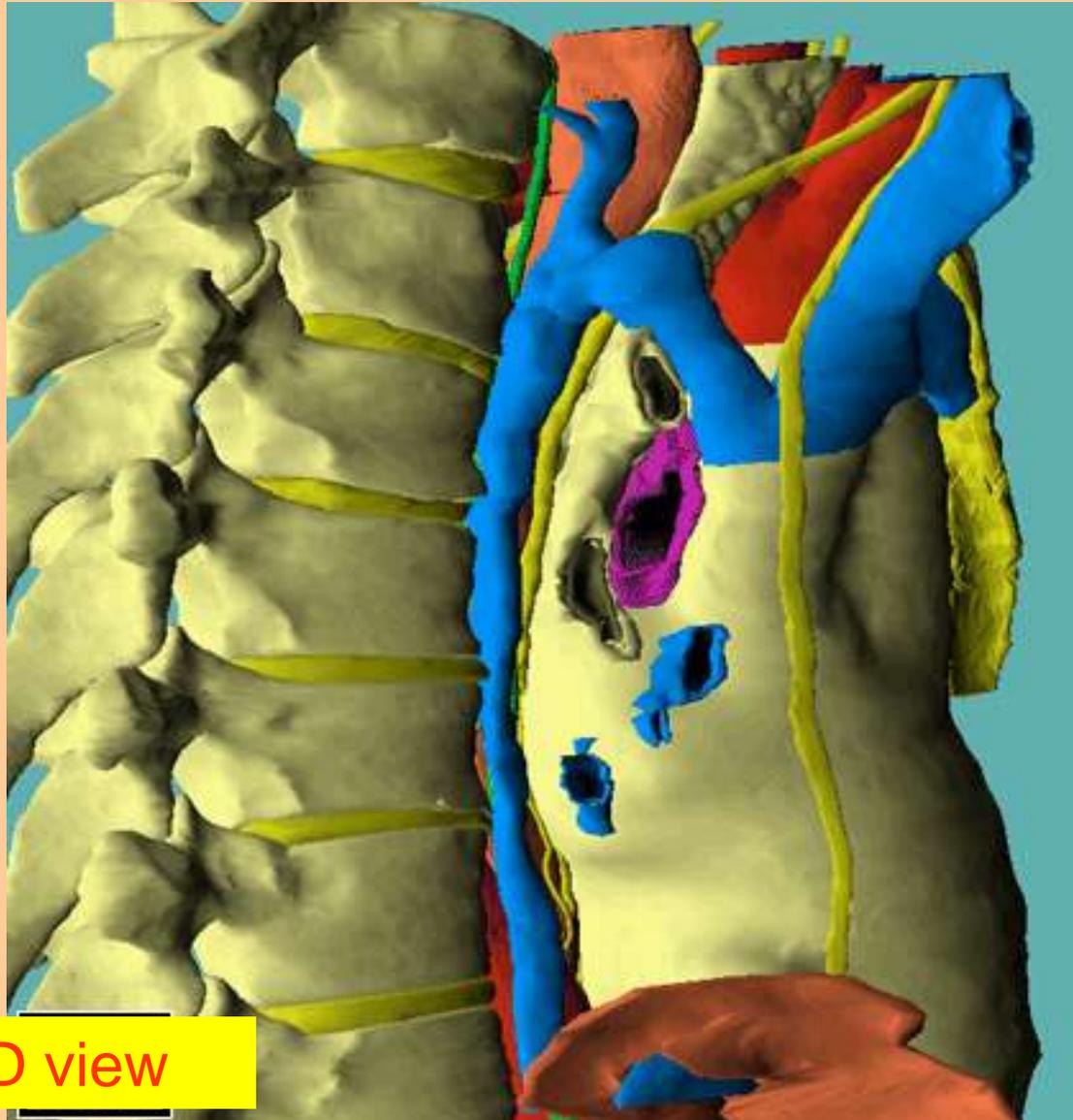

3D view

Superior mediastinum from left side

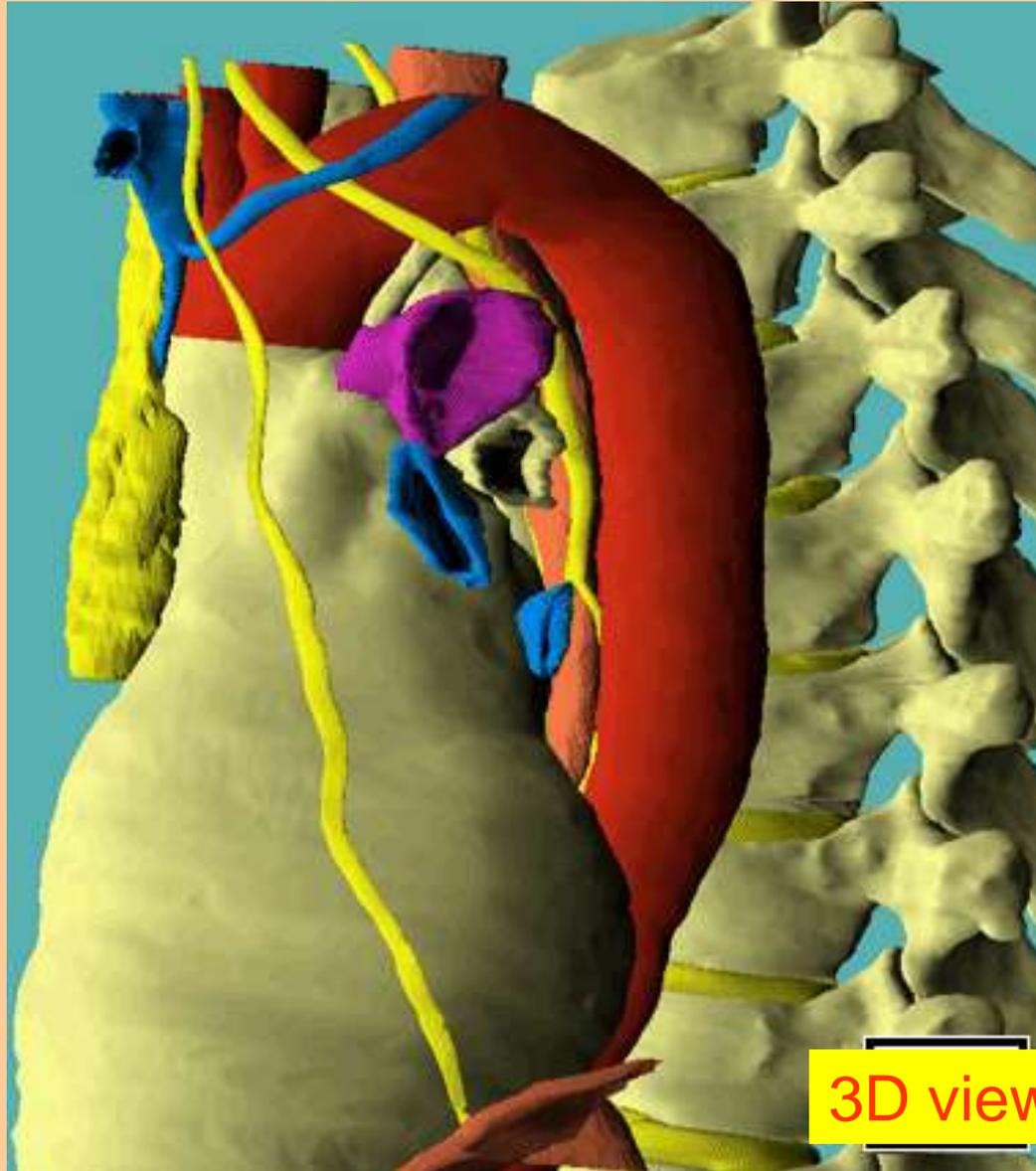

3D view

Sup. mediastinum after removing SVC

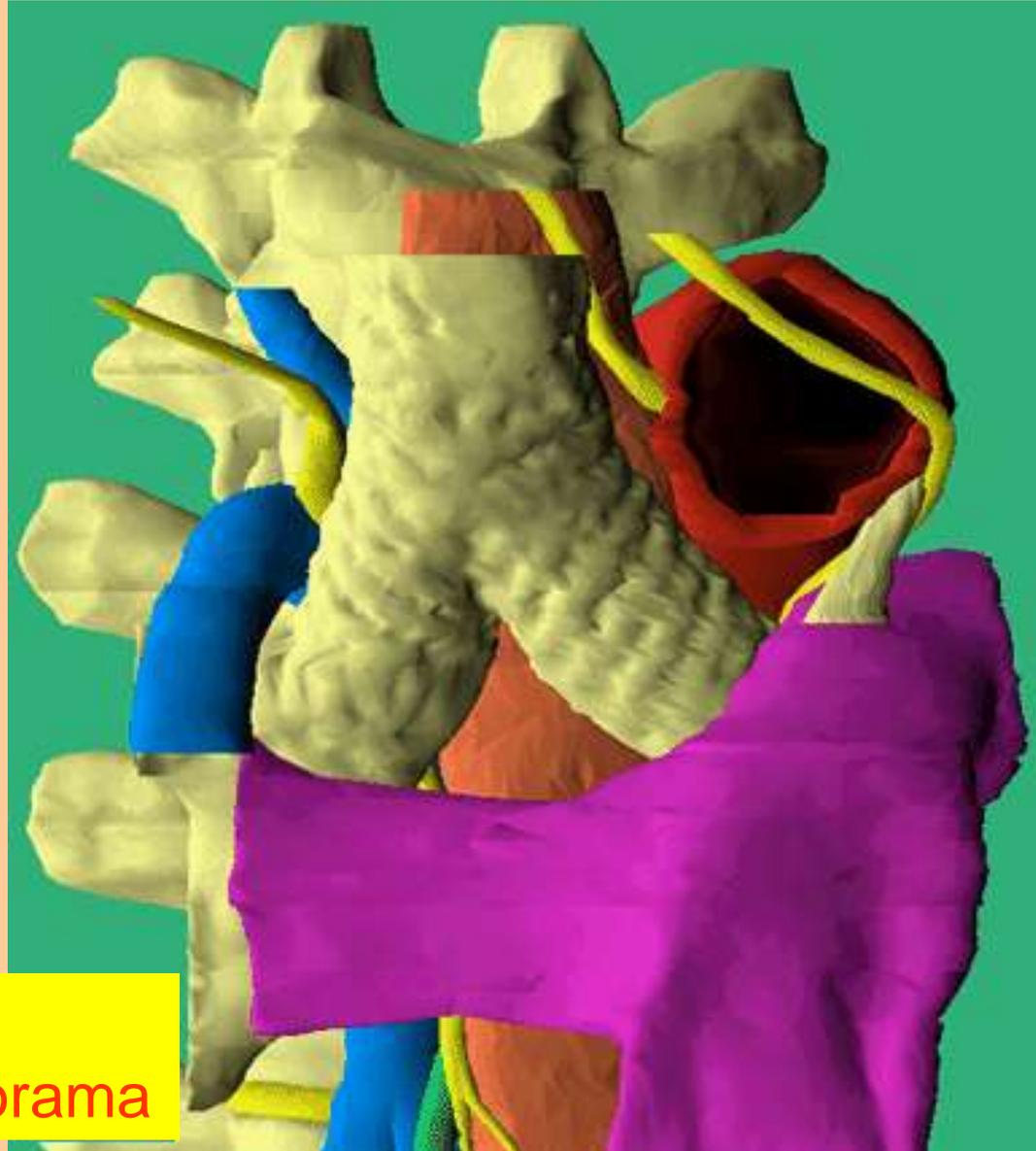

3D
panorama

Overview of mediastinum

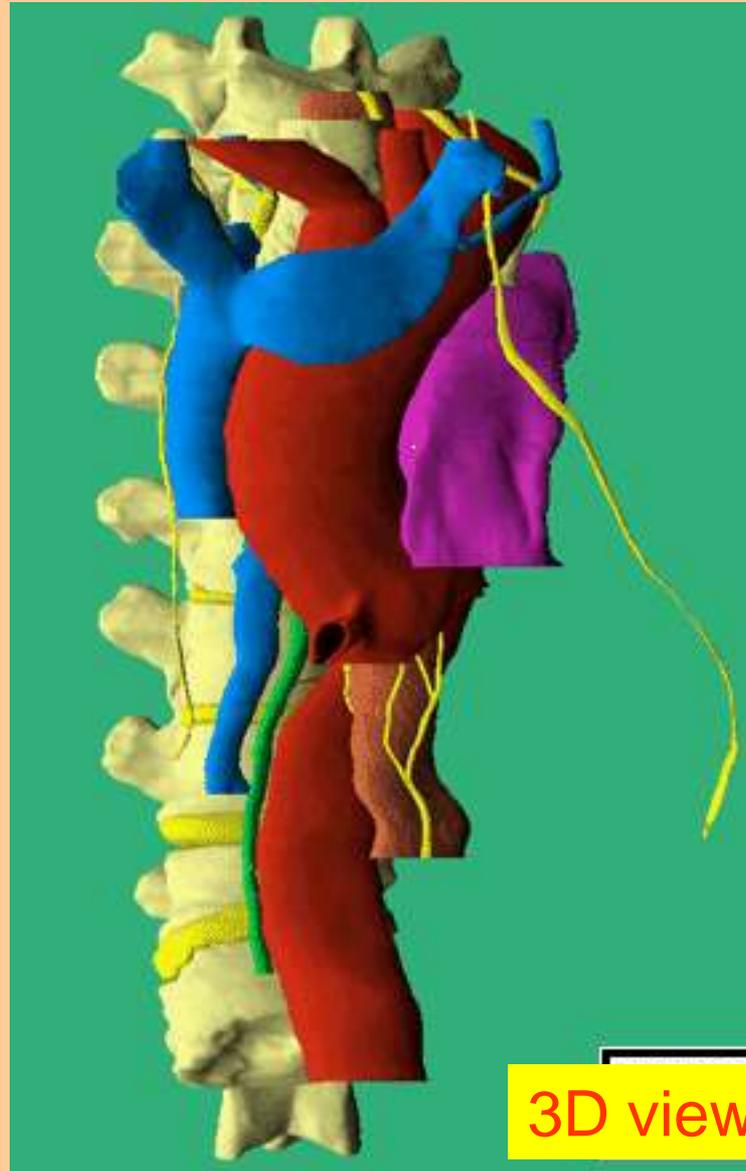

Close – up of superior mediastinum from anterior aspect

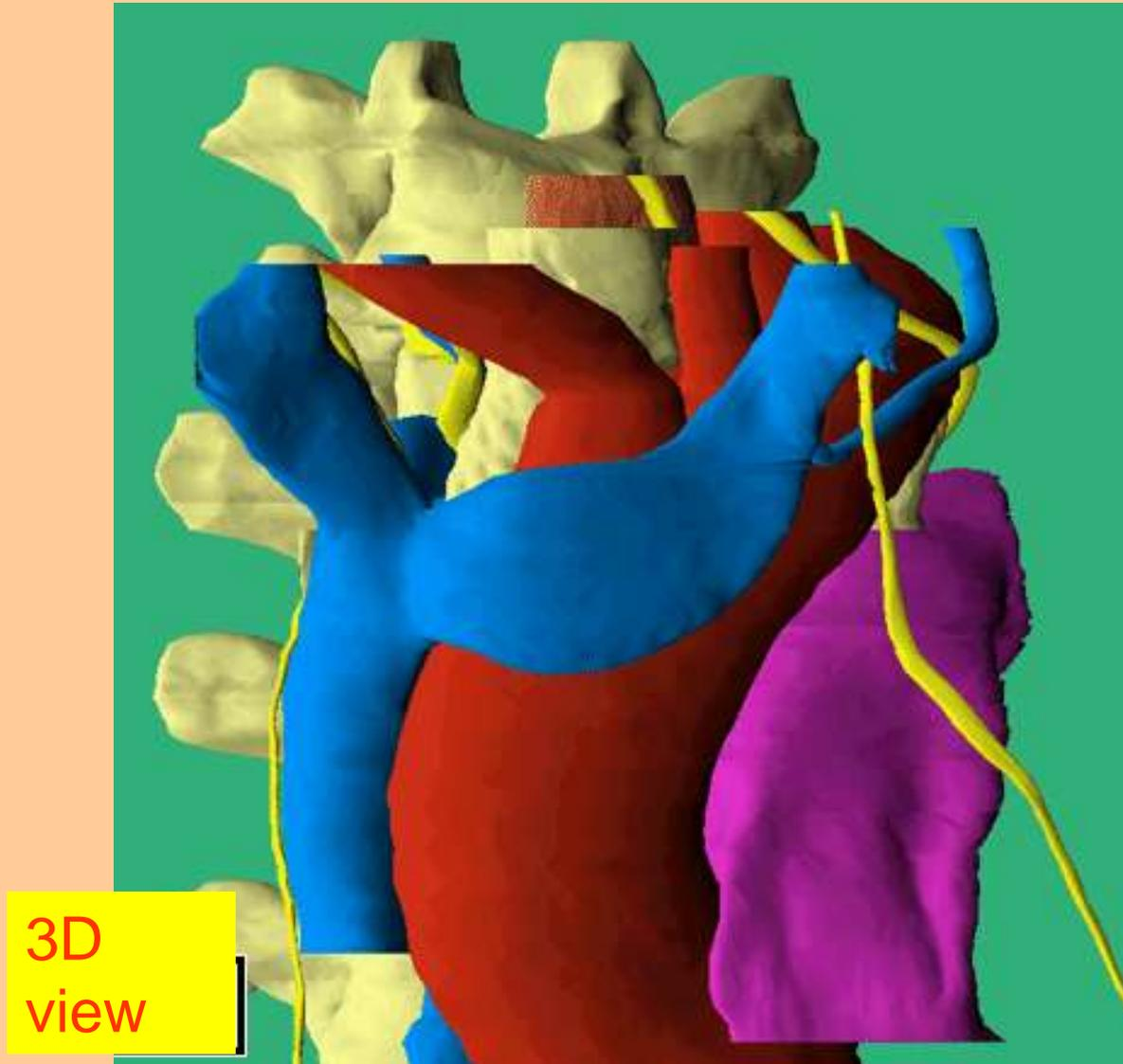

Left anterolateral view of superior mediastinum

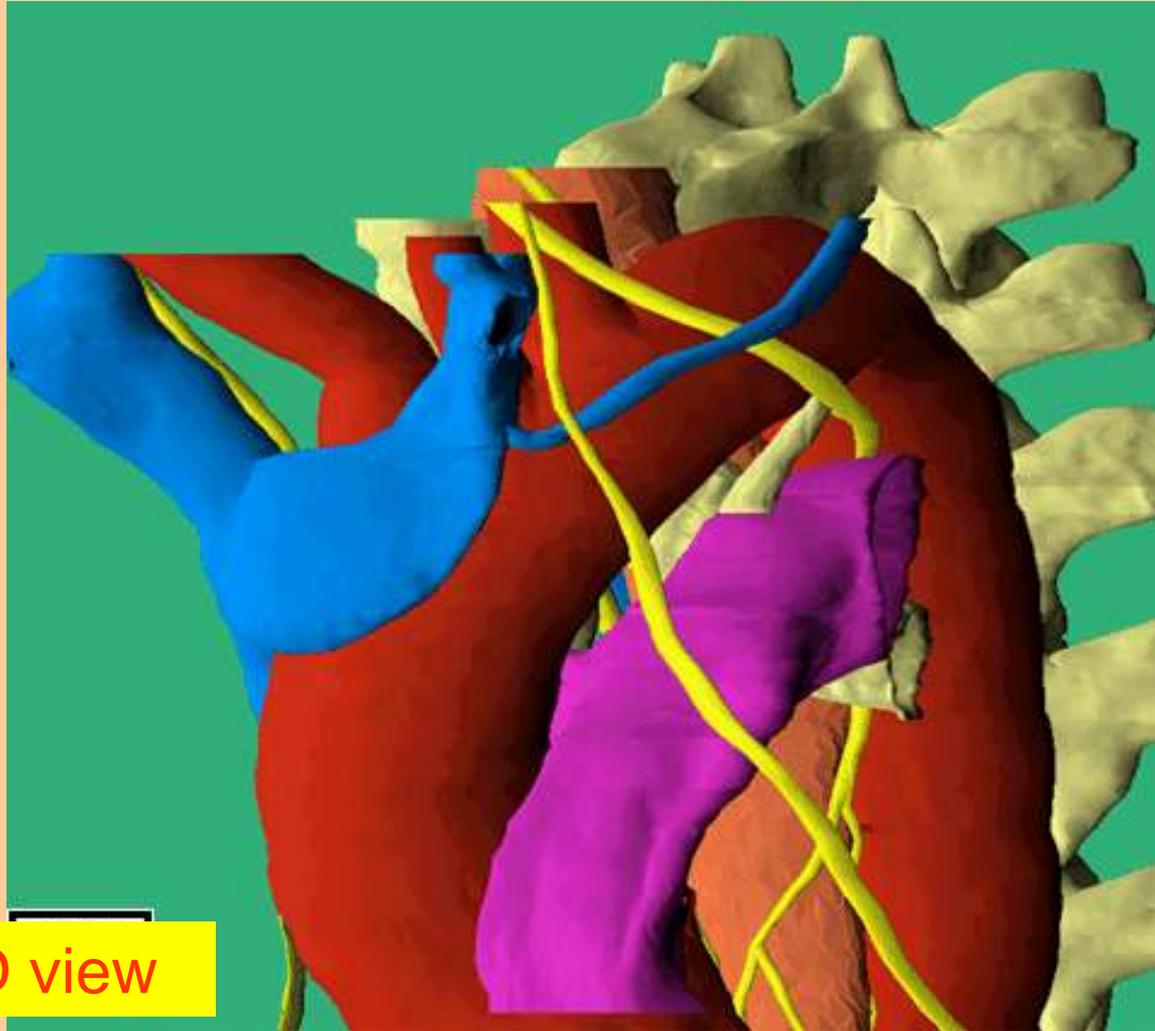

3D view

Same structures viewed from posterolateral side

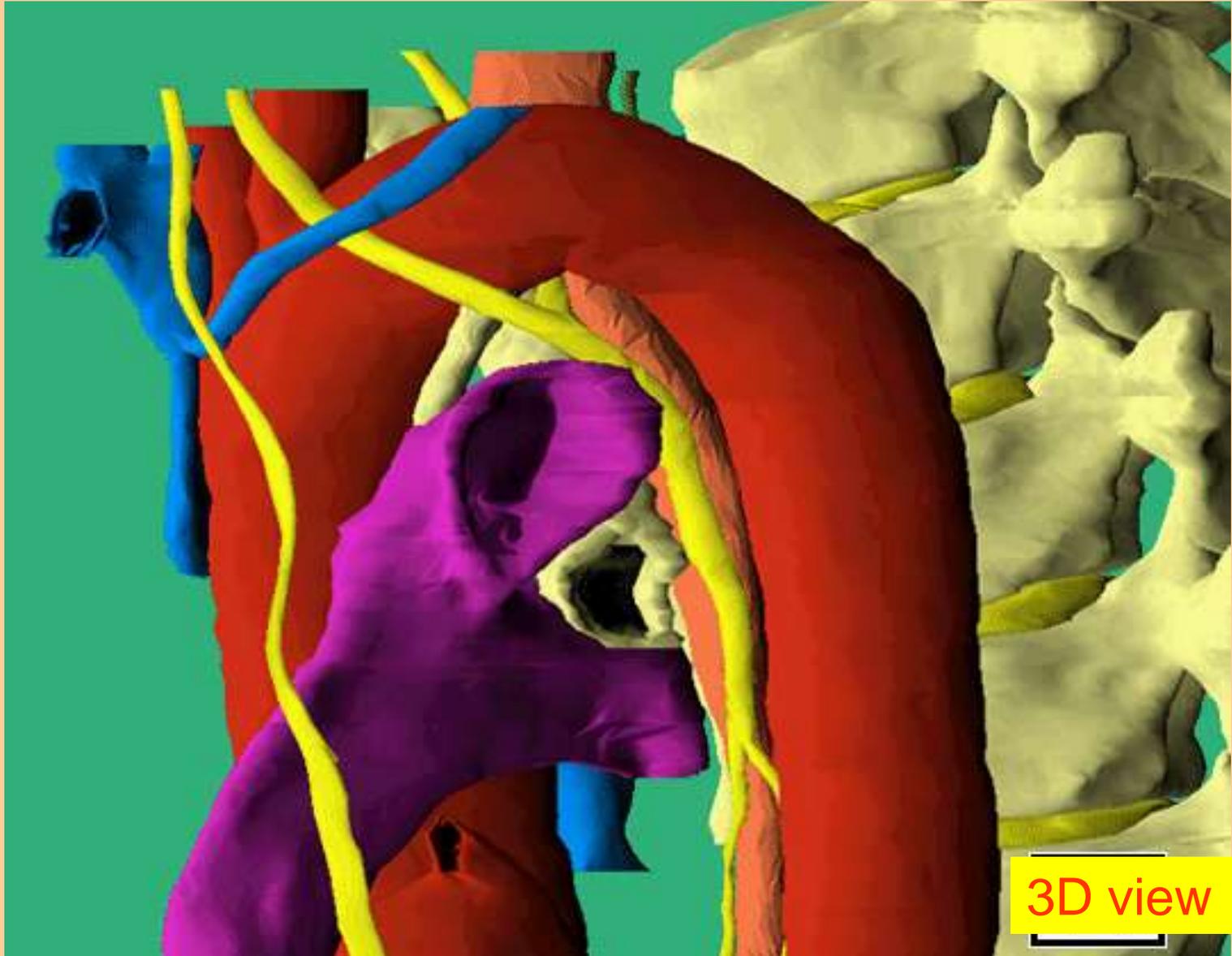

Superior mediastinum dissection viewed from inferior aspect

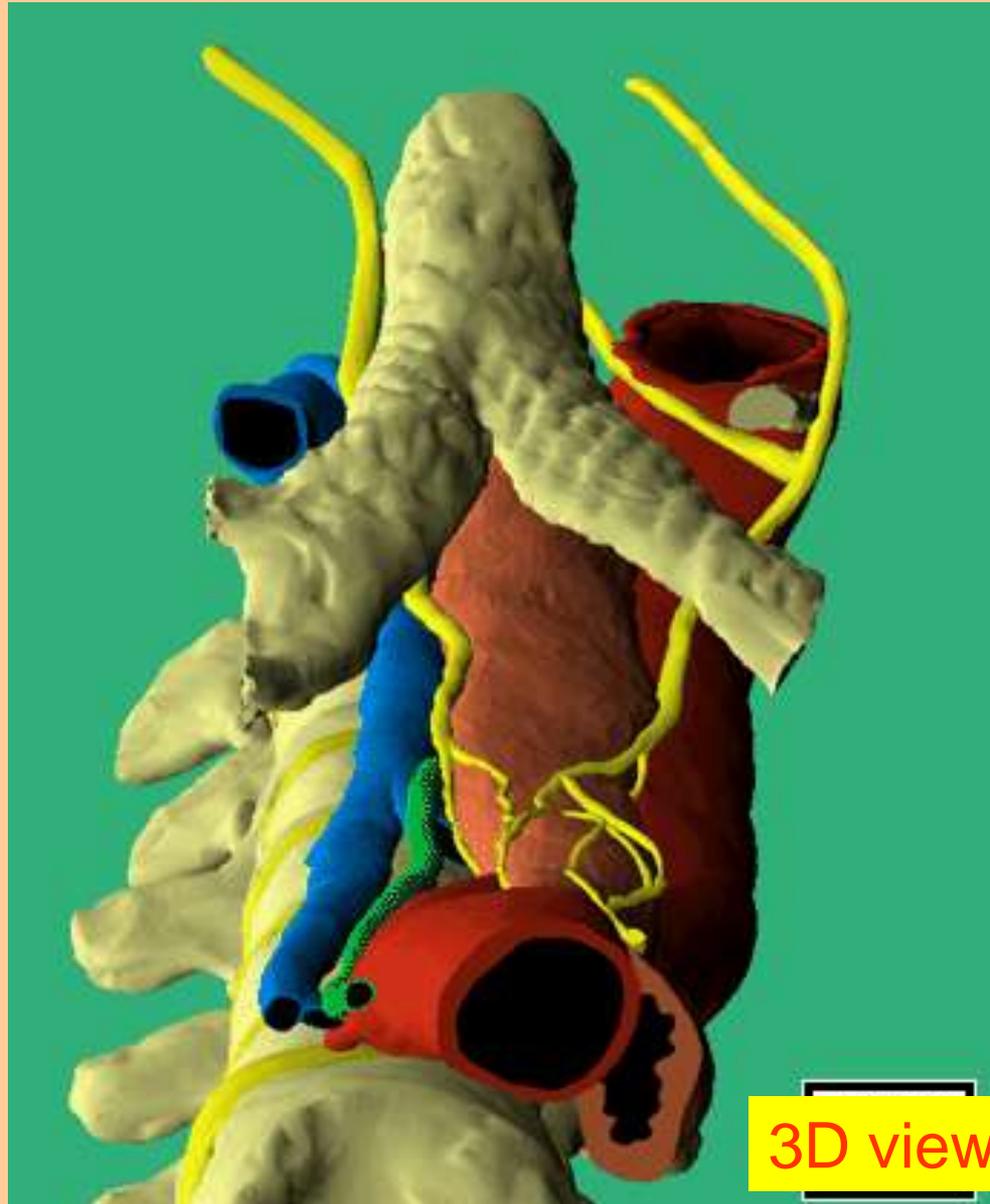

Cross – section of thorax at level of 3rd thoracic vertebra

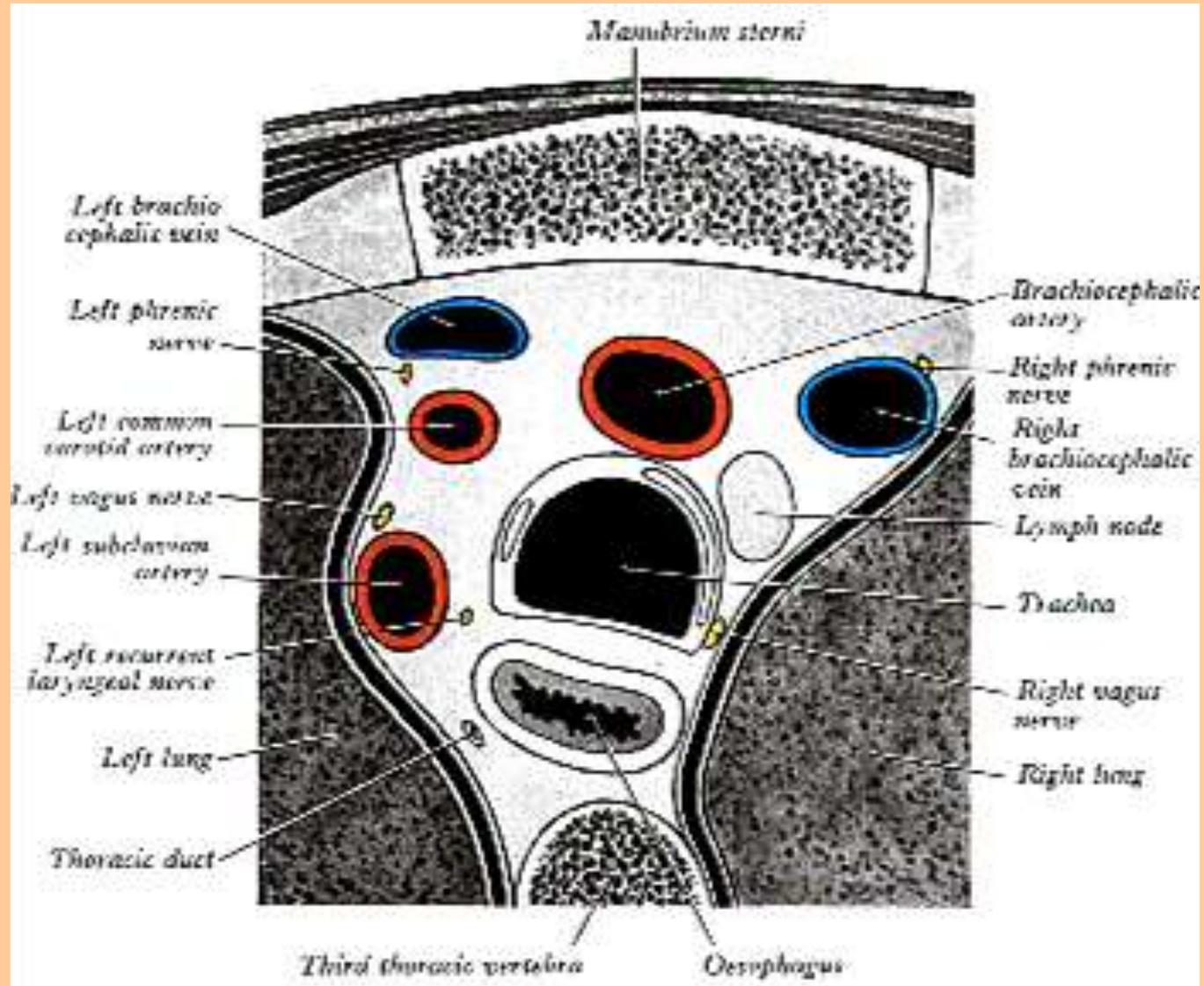

CT scan of thorax showing some structures in superior mediastinum

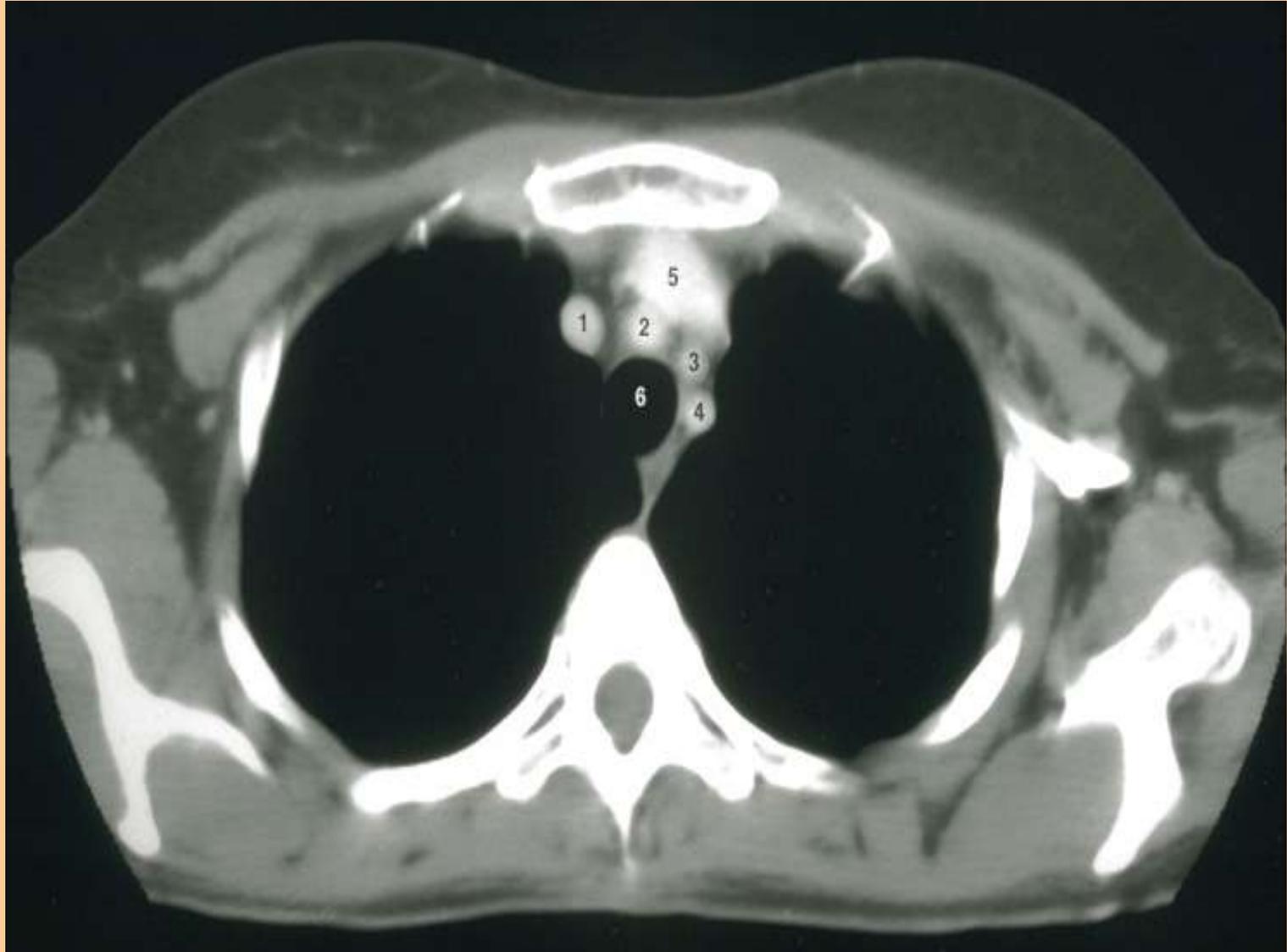

Cross – section of thorax at level of 4th thoracic vertebra

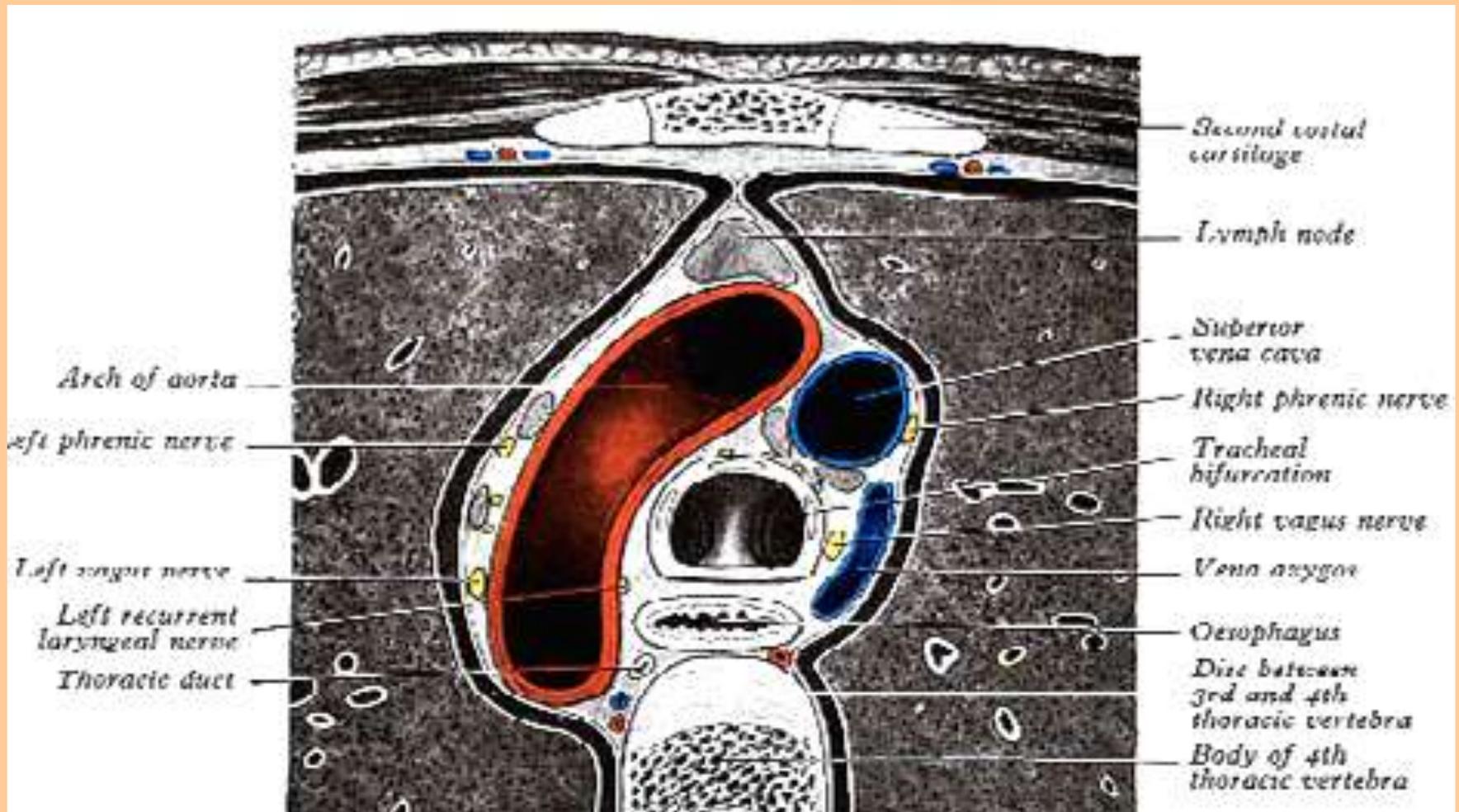

Sectional anatomy of superior mediastinum

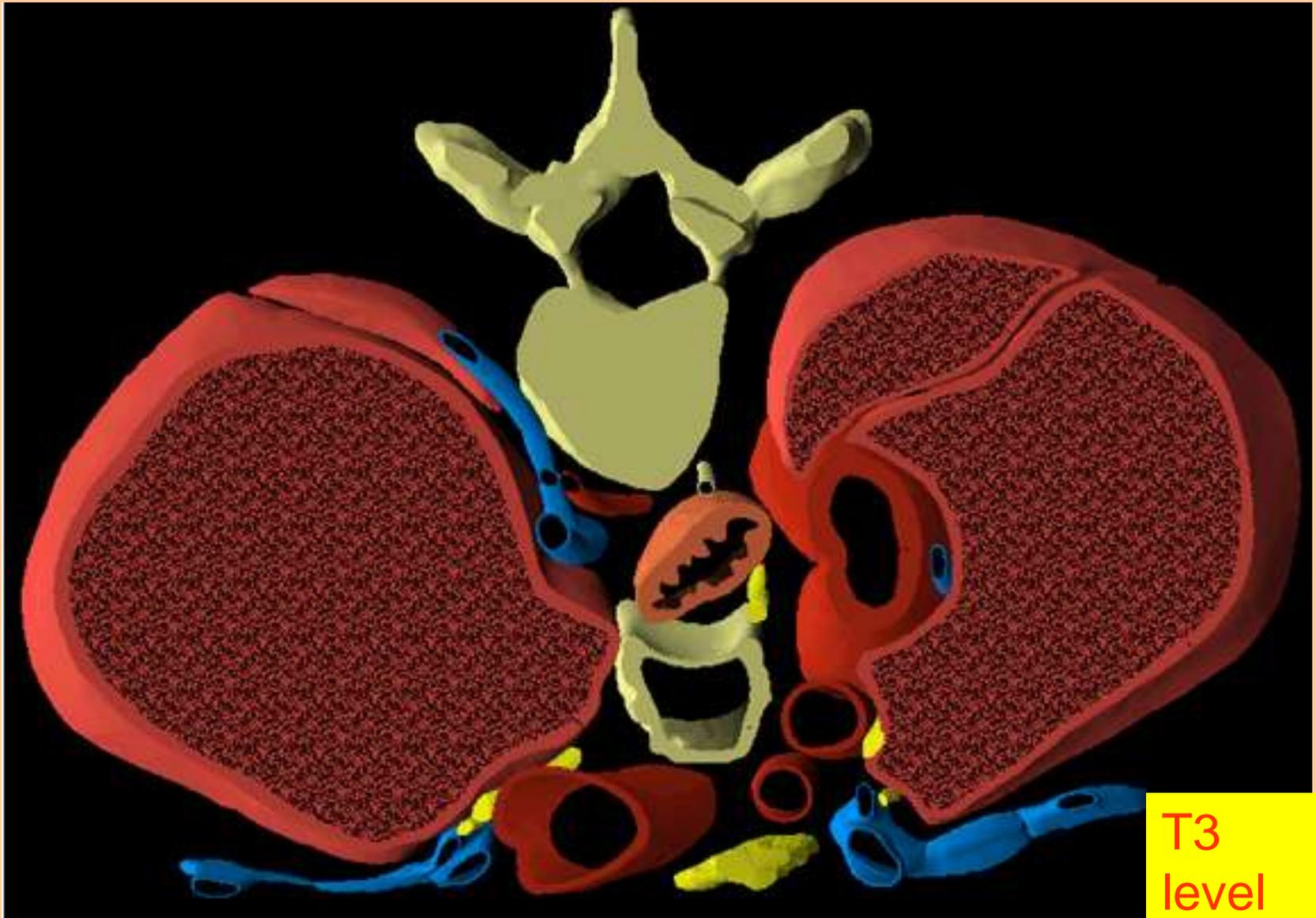

Sectional anatomy of superior mediastinum

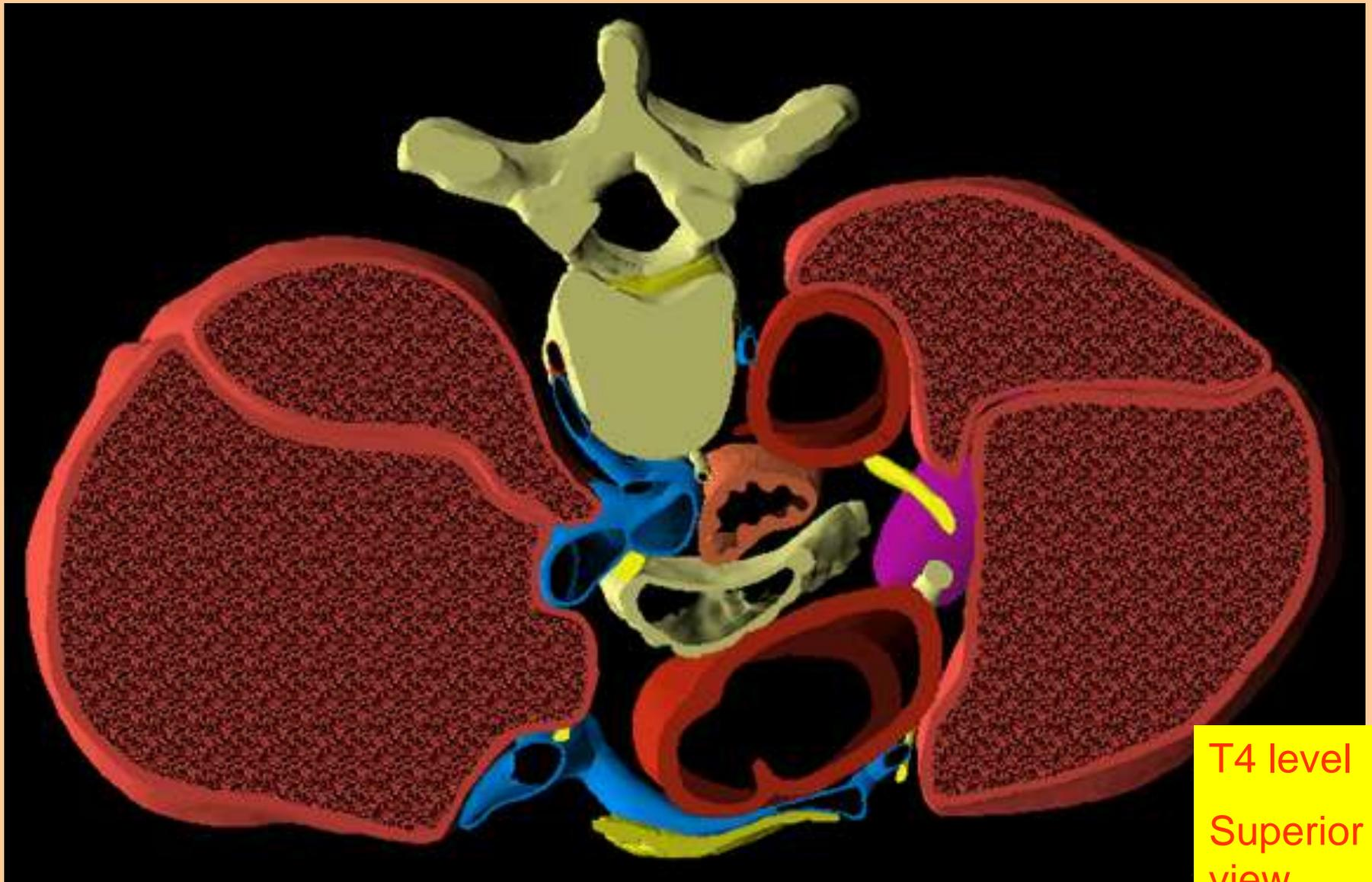

CXR – PA view

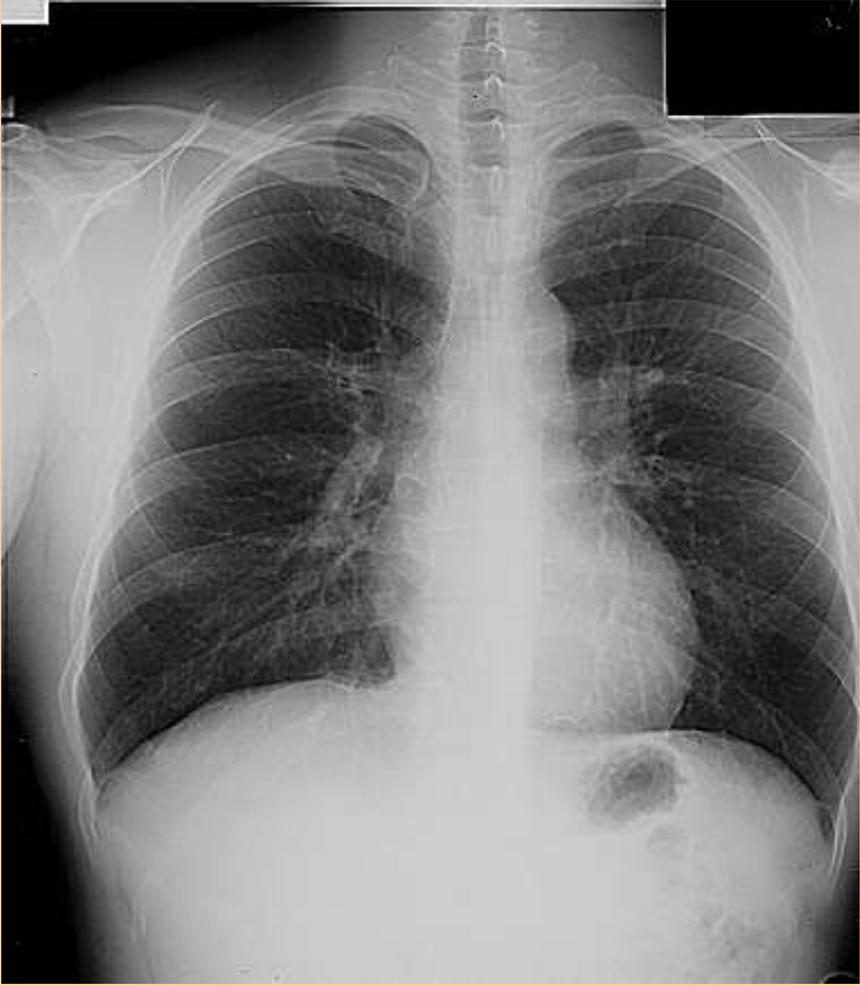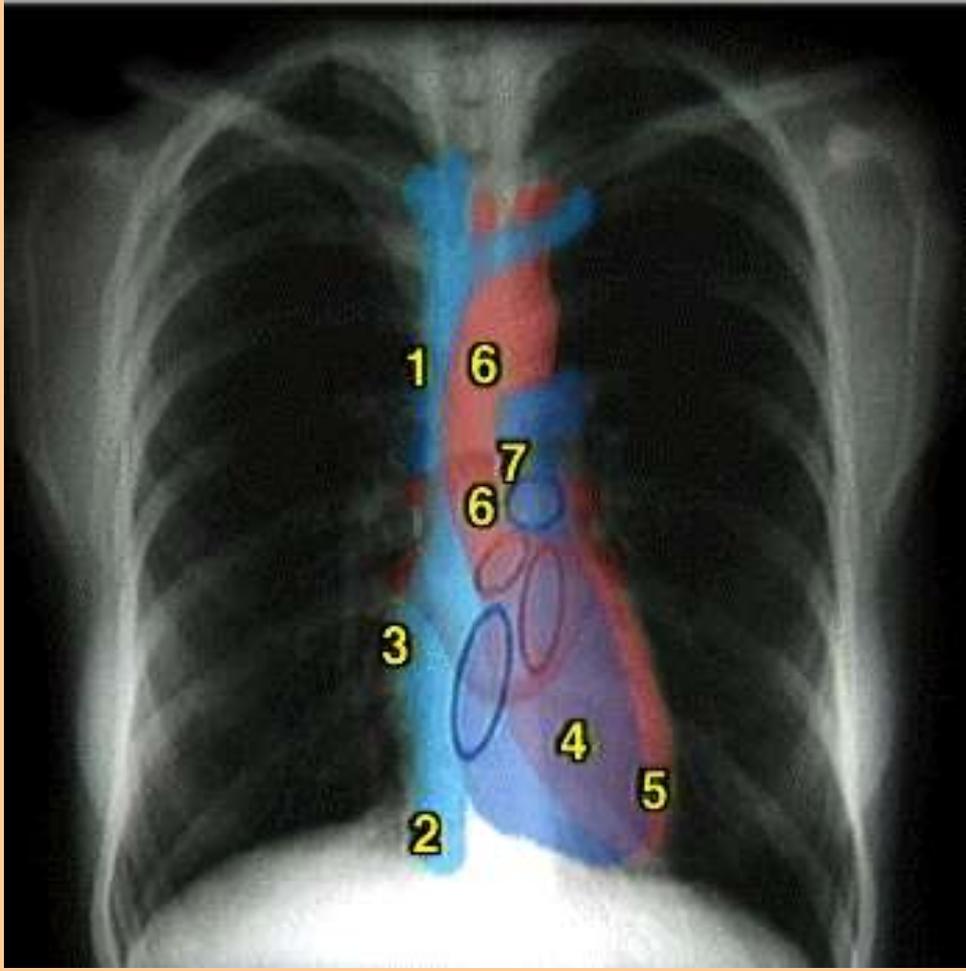

Mediastinal shift

- Agenesis / hypoplasia
- Atelectasis
- Post-pneumectomy
- Pleural effusion

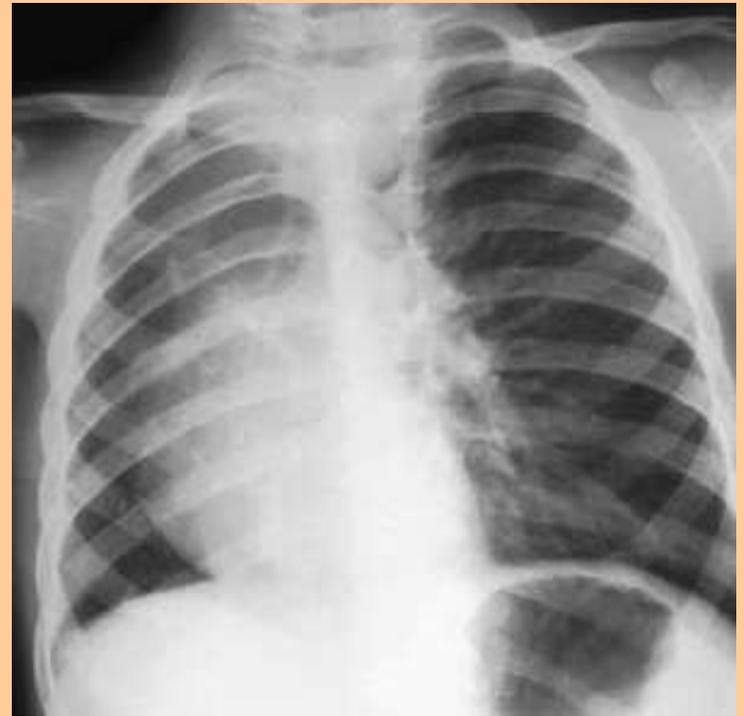

Thank you

